

## medicina intensiva



http://www.medintensiva.org/en/

## IMAGES IN INTENSIVE MEDICINE

## Nocardia abscessus epidural abscess\* Absceso epidural por Nocardia abscessus



M.V. Martínez de Pinillos Sánchez\*, T. Amat Serna, M.M. Gordillo Resina

Unidad de Cuidados Intensivos, Complejo Hospitalario de Jaén, Jaén, Spain

Available online 20 July 2022

This is the case of a 68-year-old man who works in a pet shop on topical treatment with corticoids and imiquimod. He started having descending palsy and severe respiratory failure. A cervical-dorsal magnetic resonance imaging was performed, and a collection was identified in the C1-C5 paravertebral space that was hyperintense on contrast-enhanced T2-weighted sequence, which was suggestive of an abscessified collection that continues with another

DOI of original article: https://doi.org/10.1016/j.medin.2020.

Please cite this article as: Martínez de Pinillos Sánchez MV, Amat Serna T, Gordillo Resina MM. Absceso epidural por *Nocardia abscessus*. Med Intensiva. 2022;46:598–600.

<sup>\*</sup> Corresponding author.

*E-mail address*: victoriamps@gmail.com (M.V. Martínez de Pinillos Sánchez).

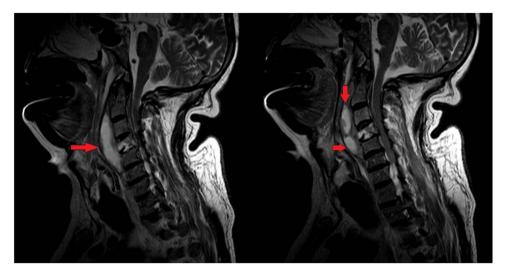

Figure 1 Abscessified collection in the C1-C5 paravertebral space, hyperintense on the T2-weighted sequence, that continues with a different C5-D1 collection (arrows).

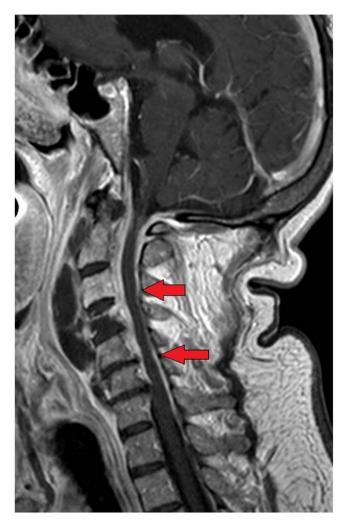

**Figure 2** Epidural damage surrounding the medullary cord from C2 to C6 on the T1-weighed sequence (arrows).

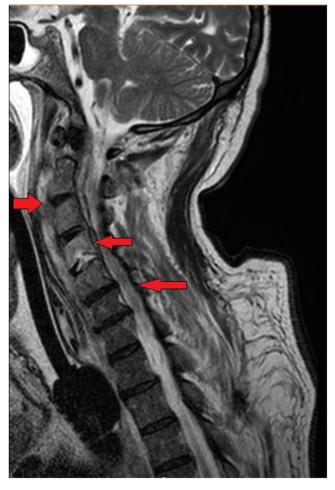

**Figure 3** Reduction of paravertebral collection and epidural inflammatory component without evidence of the collection (arrows). Also, the arrows are pointing to the persistence of damage to the C4 vertebral body.

C5-D1 collection (Fig. 1). Also, epidural damage on the T1-weighted sequence was found surrounding the medullary cord from C2 to C6 (Fig. 2). The patient underwent emergency surgery and *Nocardia abscessus* was isolated from the samples obtained. The postoperative magnetic resonance image performed confirmed a reduction of paravertebral

collection and the epidural inflammatory component without evidence of collection with persistent hyperintensity on the T2-weighted sequence and damage to the C4 vertebral body (Fig. 3). The patient's progression was satisfactory with favorable final functional outcome.